

RESEARCH ARTICLE Open Access

Frequency and type of eyelid neoplasia in Tuzla region, Bosnia and Herzegovina

Mufid Burgić^{1*}, Ermina Iljazović², Amra Nadarevic Vodenčarević³, Musfaha Burgić¹, Meliha Halilbašić⁴, Mersiha Sinanović⁴, Amer Mujkanović¹, Aida Drljević³

¹Department of Plastic and Maxillofacial Surgery, University Clinical Center, Tuzla, Bosnia and Herzegovina, ²Department of Pathology, University Clinical Center, Tuzla, Bosnia and Herzegovina, ³Department of Ophthalmology, Health Center, Tuzla, Bosnia and Herzegovina, ⁴Department of Ophthalmology, University Clinical Center Tuzla, Bosnia and Herzegovina

ABSTRACT

Introduction: Benign and malignant tumors can arise from each of the eyelid layers. Our aim was to investigate the frequency and distribution of the eyelid tumors in tertiary health institution in Tuzla Region in Bosnia and Herzegovina.

Methods: We analyzed medical records for all the patients treated for eyelid malignancies in University Clinical Center Tuzla, from January 2012 to December 2016. Demographic, clinical, and pathological data were collected and analyzed.

Results: A total of 89 patients were treated during the 5-year period. Forty-seven of the patients were male (52%) and 42 (48%) were female. Patients' age ranged from 11 to 92 years, with the mean age of 66.6 years. The most common eyelid malignancy was basal cell carcinoma (BCC) (80.95%), followed by squamous cell carcinoma (14.29%), Merkel cell carcinoma (3.17%), and melanoma (1.59%).

Conclusion: The annual incidence of eyelid tumors in Tuzla region is about 3.73/100,000 population. Majority of the malignant tumors were BCC, while melanoma was the least frequent. Most frequent benign lesions were seborrheic keratosis and benign nevi.

Key words: Eyelid; neoplasia; incidence; Tuzla, Bosnia and Herzegovina

INTRODUCTION

Eyelid skin is not only the thinnest skin of the body but also among the most common sunlight-exposed areas of the skins. Apart from subcutaneous fat layer, eyelid contains all other skin structures that can be the origin of various benign or malignant tumors. Eyelid tumors could be cosmetically disturbing to patients as well as diagnostically difficult for family physicians, dermatologists, ophthalmologists, and plastic surgeons. Although there are some studies of eyelid tumors in the literature, most of them focused on the relative frequency of benign and malignant eyelid tumors (1-4). In a study of Sean et al., the most common eyelid malignancy was basal cell carcinoma (BCC) (71.8%), followed by squamous cell carcinoma (9.7%), melanoma (9.2%), and sebaceous cell carcinoma (7.3%). The most common benign lesions were seborrheic keratosis (19.7%),

Submitted: 10 January 2018/Accepted: 20 March 2018

DOI: https://doi.org/10.17532/jhsci.2018.492



© 2018 Mufid Burgić, et al. licensee University of Sarajevo - Faculty of Health Studies. This is an Open Access article distributed under the terms of the Creative Commons Attribution License (https://creativecommons.org/licenses/by/4.0/), which permits unrestricted use, distribution, and reproduction in any medium, provided the original work is properly cited.

^{*}Corresponding author: Mufid Burgic, Department of Plastic and Maxillofacial Surgery, University Clinical Center Tuzla, Maršala Tita 60, 75000 Tuzla, Bosnia and Herzegovina. E-mail: burgicmufic@yahoo.com

followed by lipogranuloma (13.7%), intradermal nevus (12.2%), and hidrocystoma (5).

The aim of this study is to investigate the incidence, frequency, and distribution of malignant and benign eyelid tumors as well as demographic properties of the treated patients in Tuzla region, Bosnia and Herzegovina.

METHODS

We searched the medical records for patients treated due to eyelid tumors at the University Clinical Center Tuzla, Bosnia and Herzegovina, from January 2012 to December 2016. We recorded the age, sex, tumor size, and histopathological diagnosis of the lesions. Clinical staging of the disease was determined by analysis of the clinical and pathological data.

We used descriptive statistics to calculate the arithmetic means, absolute and relative frequencies, and incidence.

RESULTS

There were 89 patients treated for eyelid tumors in the 5-year period in Tuzla region, Bosnia and Herzegovina. The mean age of patients treated for an eyelid lesion was 66.6 years. Of the eyelid lesions, 71% were malignant and 29% were benign. Two patients were younger than 30 years (age 11 and 14 years), but the majority were older than 50 years. The most common eyelid malignancy was BCC (80.95%), followed by squamous cell carcinoma (14.29%), Merkel cell carcinoma (3.17%), and melanoma (1.59%). Gender distribution showed that there were 42 (48%) female and 47 (52%) male patients diagnosed with eyelid carcinomas, yielding in odds ratio 1:1 Table 1.

The demographic data and clinical features of benign eyelid tumors are shown in Figure 1. In the group of benign lesions, the most common diagnoses were intradermal nevus (19.2%), seborrheic keratosis (19.2%), hidrocystoma (7.7%), and verruca vulgaris (3.8%). The demographic data of malignant eyelid tumors are shown in Figure 2. In the group of malignant tumors, the most common tumors were BCC (80.95%), which were predominantly found on the lower eyelids (92.16%)

and female predominance (51.06%). Squamous carcinoma (SCC) was the second most common eyelid malignancy (14.29%) and showed a predilection for the lower eyelid involvement and male predominance (55.56%).

The annual crude incidence of the malignant tumors was 3.7/1,00,000 population.

DISCUSSION

To the best of our knowledge, this is the first study of the frequency and distribution of eyelid lesions in population in Tuzla region, Bosnia and Herzegovina. We saw 89 patients with eyelid tumor in the past 5 years. This study did not include patients with eyelid tumors who applied to dermatologists and ophthalmologist. However, as the majority of patients with eyelid lesions are treated by plastic surgeon, this study gives a remarkable knowledge about the distributions of eyelid tumors in Tuzla, Bosnia and Herzegovina. Furthermore, we emphasize that we reviewed only histopathologically proven cases. Most patients are referred to our clinic due to suspicions lesions that may be malignant or when a major surgical reconstruction is necessary. Hence, this likely explains the over presentation of malignant cases in this study.

A largest reported study in Europe for the frequencies of eyelid tumors was published in Switzerland (1) with a total of 5504 cases. In their study, five most frequent subtypes of eyelid tumors were squamous cell papilloma (26%), seborrheic keratosis, melanocytic nevus (20%), hidrocystoma (8%), and xanthoma/xanthelasma (6%). Furthermore, the authors stated that benign tumors represented 84% of the cases. In this study, the most common eyelid malignancy was BCC (80.95%), followed by squamous cell carcinoma (14.29%), Merkel cell carcinoma (3.17%), and melanoma (1.59%). Malignant lesions were observed in 63 patients (71%), while benign lesions were observed only in 26 patients (29%). In various other studies, malignancy ranged from 10.8 to 48% (4-8). Possible reason why we have 71% of malignant cases is that the doctors in the primary care have not referred the patients with benign lesions to plastic surgeon rather than to dermatologist or ophthalmic surgeon. In our country, there is not known guideline for referring patients

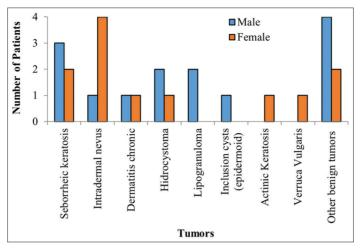

FIGURE 1. Distributions of benign eyelid tumors in Tuzla region from 2011 to 2016.

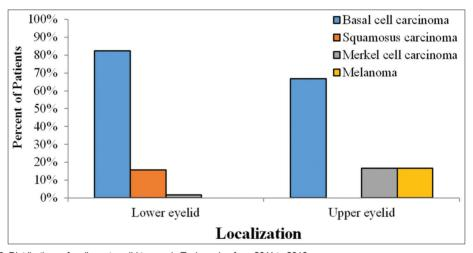

FIGURE 2. Distributions of malignant eyelid tumors in Tuzla region from 2011 to 2016.

from primary to secondary care. This study shows an equal male/female distribution of eyelid tumors. The possible reason for this is the equal exposition to the sun.

The sites of cancer on the lower and upper eyelids were analyzed with 80.9 and 19.1%. The lower eyelid was also the most common site for malignant tumors (90.5%). The mean age in this study is 66.6 years. It is known that BCC progresses very slowly and is asymptomatic in the early phase. It is also reported that patients with BCC are aware of the presence of a lesion for an extended period of time before visiting a physician

and diagnosis (9,10). BCC occurs clinically, initially as a red papule that progressively enlarges. Its main feature is the star-shaped edge. Similar to our results, results from other countries show that BCC is the most frequent malignant tumor of the eyelid (1,11).

The authors concede that this study may not represent the entire Bosnia and Herzegovina population and that without national and state registries, it is nearly impossible to do so. Currently, Bosnia and Herzegovina is one of the rare European countries that does not have national registries, so it is impossible to know the exact number of eyelid tumors in

TABLE 1. Eyelid carcinomas gender distribution for a 5-year period (2012–2016) in Tuzla region

Year of operation	Male	Female	Total
2012	10	9	19
2013	9	6	16
2014	12	6	18
2015	9	11	20
2016	7	10	17
Total	47	42	89

our country. This study provides an interesting overview of eyelid tumor in the University Clinic Center in Tuzla that is currently covering the biggest canton in Bosnia and Herzegovina.

CONCLUSION

This study is the first study about eyelid tumors in the region of Tuzla, Bosnia and Herzegovina, and it shows similar results comparing with countries in a region. The annual incidence of eyelid tumors in Tuzla region is about 3.73/1,00,000 population. Majority of the malignant tumors were BCC, while melanoma was the least frequent. Most frequent benign lesions were seborrheic keratosis and benign nevi.

CONFLICTS OF INTEREST

Authors declare no conflict of interest.

REFERENCES

- Deprez M, Uffer S. Clinicopathological features of eyelid skin tumors. A retrospective study of 5504 cases and review of literature. Am J Dermatopathol 2009;31(3):256-62.
 - https://doi.org/10.1097/DAD.0b013e31819618616.
- Sotiropoulos G, Gartzios C, Raggos V, Papoudou-Bai A, Ntountas I, et al. Eyelid tumors at the university eye clinic of Ioannina, Greece: A 30-year retrospective study. Middle East Afr J Ophthalmol 2015;22:230-2.
 - https://doi.org/10.4103/0974-9233.151881.
- Gundogan, FC, Yolcu U, Tas A, Sahin OF, Uzun S, Cermik H, et al. Eyelid tumors: Clinical data from an eye center in Ankara, Turkey. Asian Pac J Cancer Prev 2015:16:4265-9.
 - https://doi.org/10.7314/APJCP.2015.16.10.4265.
- Ho M, Liu DT, Chong KL, Ng HK, Lam DS. Eyelid tumours and pseudotumours in Hong Kong: A ten-year experience. Hong Kong Med J 2013;19:150-5.
- Sean P, Dat TV, Rona ZS. Malignant and benign eyelid lesions in San Francisco: Study of a diverse urban population. Am J Clin Med 2011;8:40-6.
- Pornpanich K, Chindasub P. Eyelid tumors in Siriraj hospital from 2000-2004. J Med Assoc Thai 2005;88:11-4.
- Sunderraj P. Malignant tumours of the eye and adnexa. Indian J Ophthalmol 1991:39:6-8.
- Shivani A, Ruchika P, Deepak CM, Ruchi K. Clinical Study of Epidemiology and Histopathological Correlation of Lid Tumours in Indian Population. BJ Kines Natl J Basic Appl Sci 2016;8:1-10.
- Margo CE, Waltz K. Basal cell carcinoma of the eyelid and periocular skin. Surv Ophthalmol 1993;38(2):169-92.
 - https://doi.org/10.1016/0039-6257(93)90100-L.
- Bagheri A, Tavakoli M, Kanaani A, Zavareh RB, Esfandiari H, Aletaha M, et al. Eyelid masses: A 10-year survey from a tertiary eye hospital in Tehran. Middle East Afr J Ophthalmol 2013;20(3):187-92.
 - https://doi.org/10.4103/0974-9233.114788.
- Cook BE Jr. Bartley GB. Epidemiologic characteristics and clinical course of patients with malignant eyelid tumors in an incidence cohort in Olmsted county, Minnesota. Ophthalmology 1999;106(4):746-50.
 - https://doi.org/10.1016/S0161-6420(99)90161-6